FIG. 1



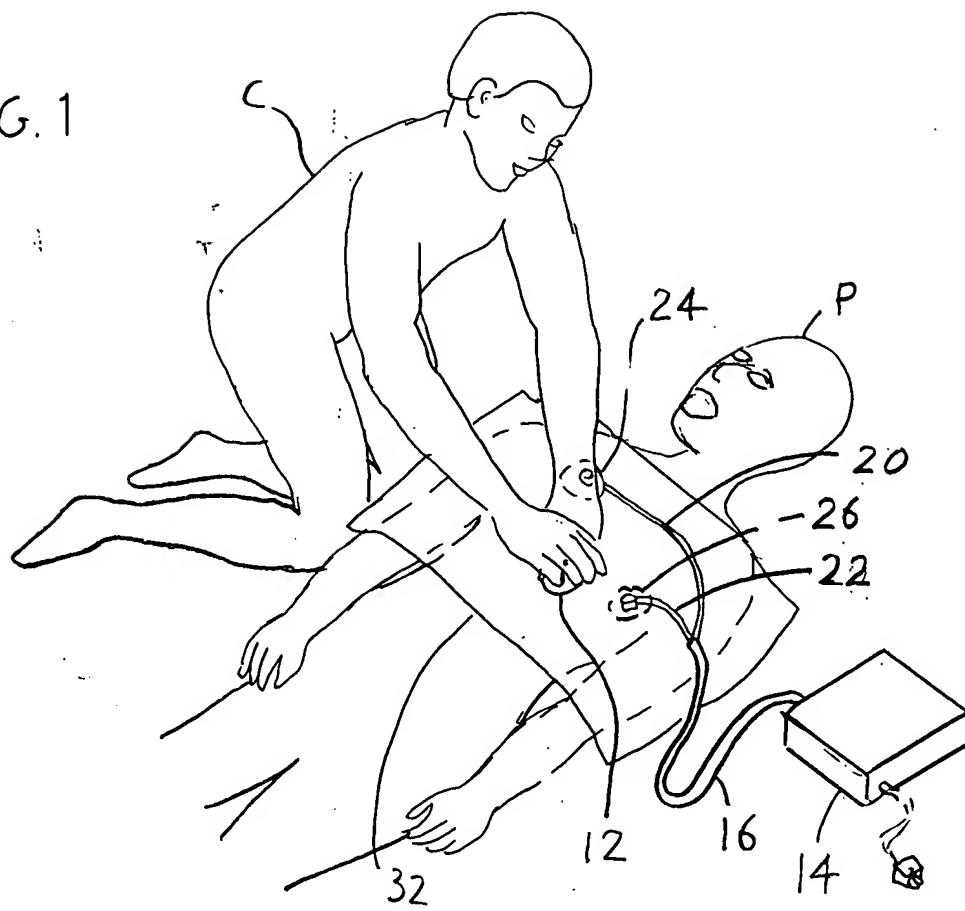

2/8

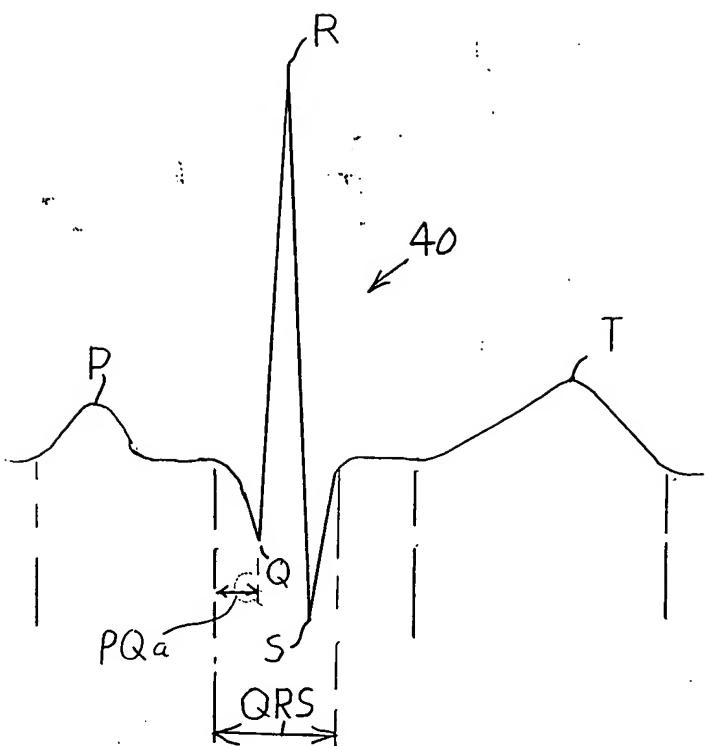

FIG.2

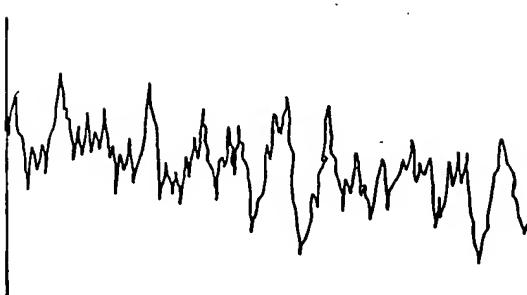

FIG.3

BEST AVAILABLE COPY



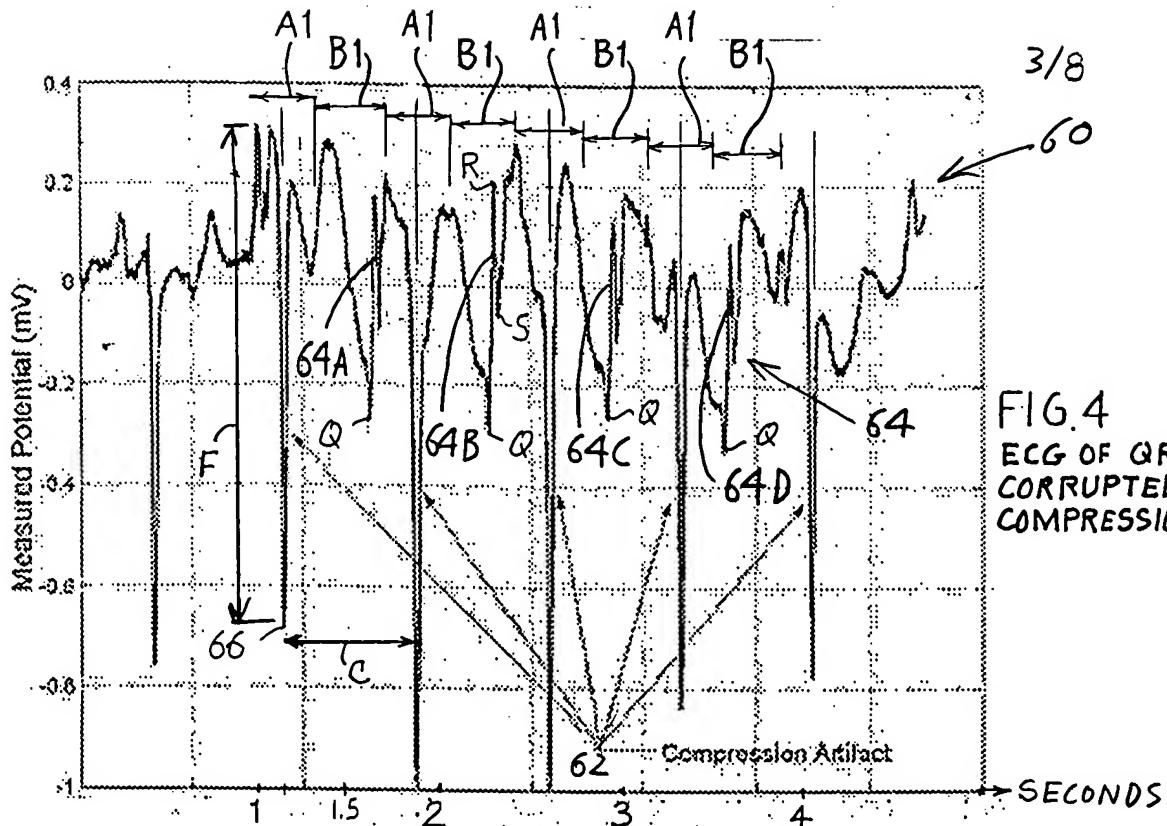

BEST AVAILABLE COPY



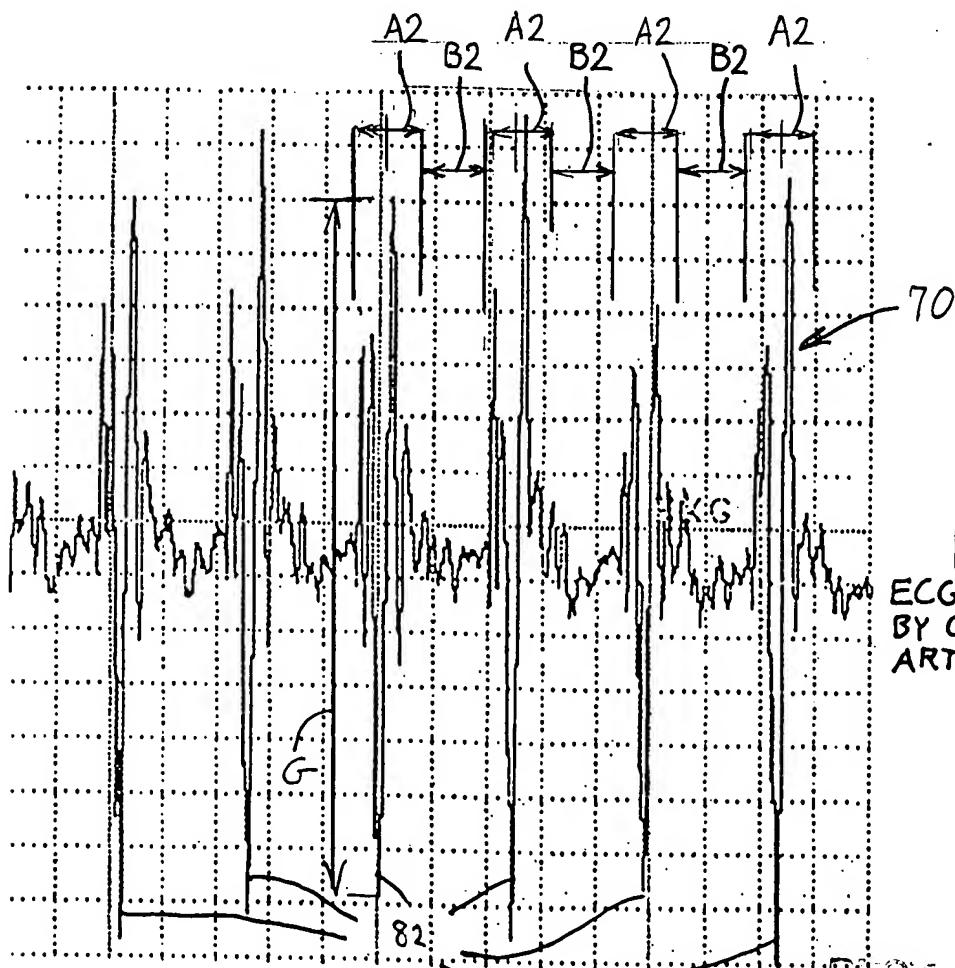

BEST AVAILABLE COPY

4/8

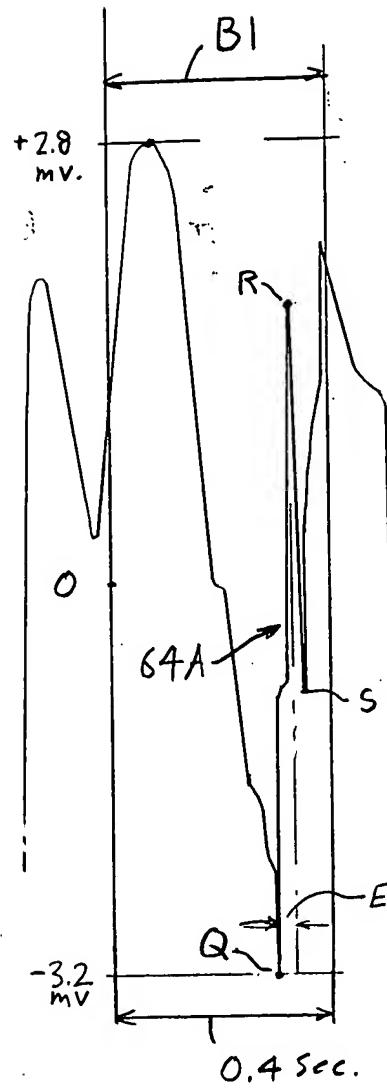

FIG. 6

BEST AVAILABLE COPY

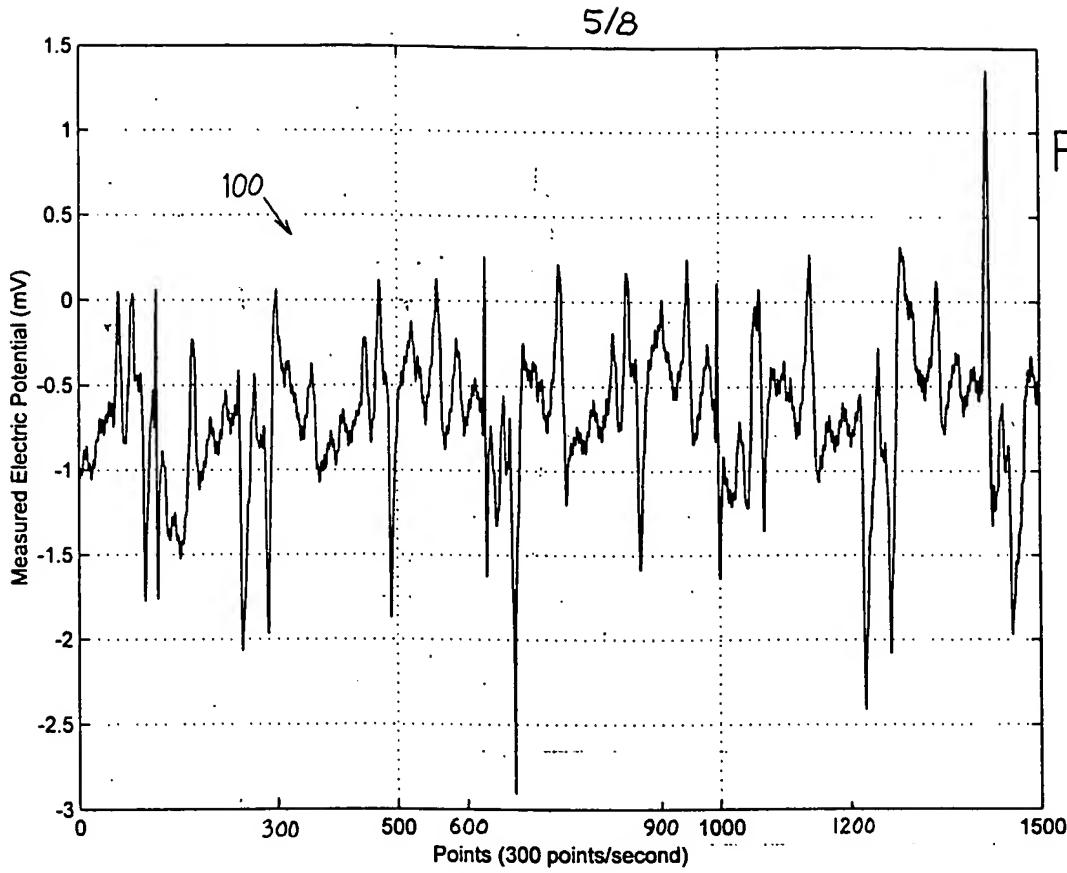

FIG. 7

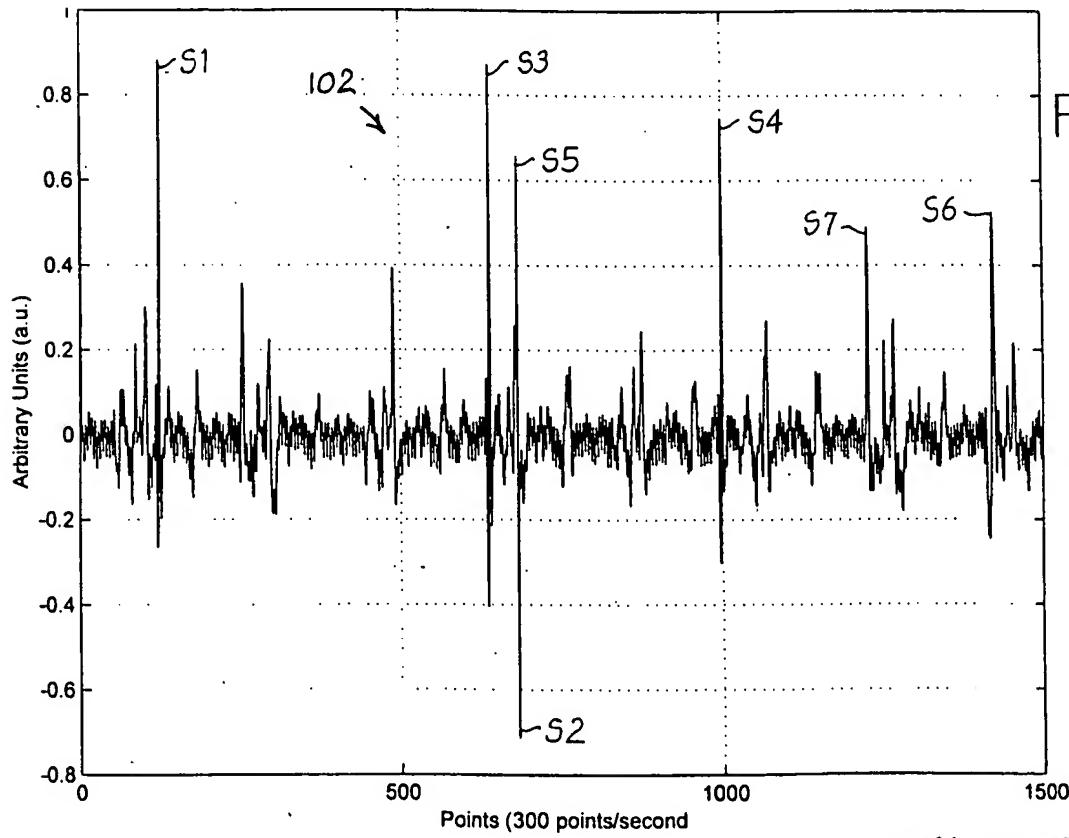

FIG. 8

BEST AVAILABLE COPY

6/8

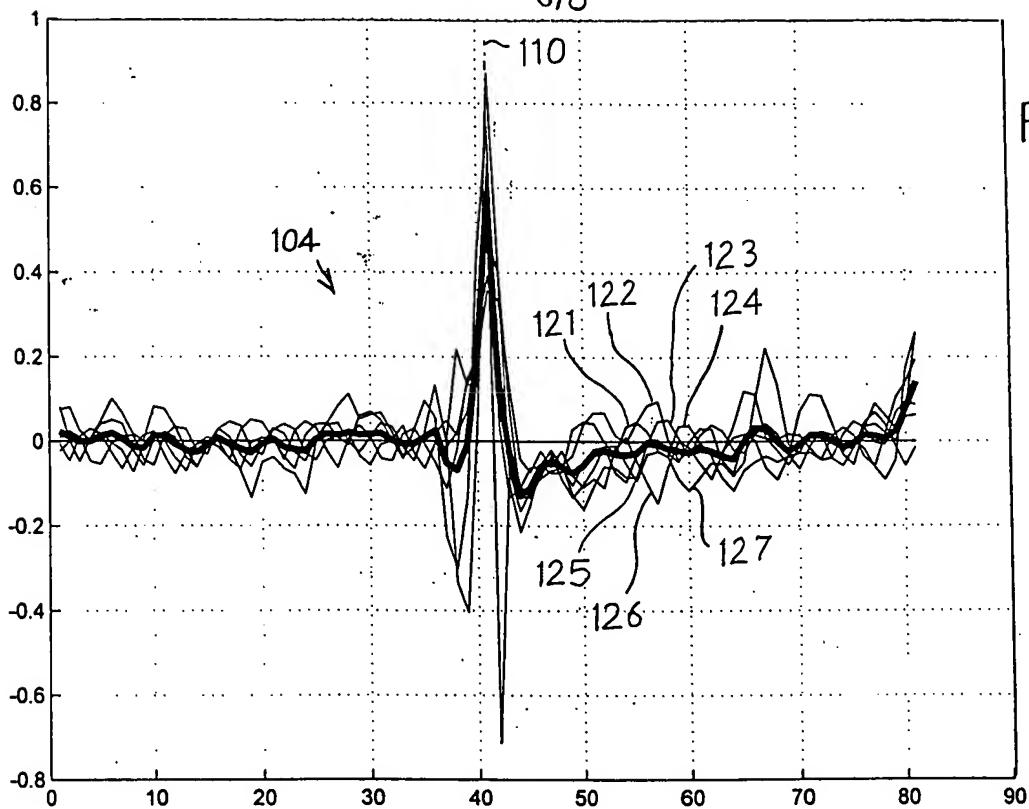

FIG.9

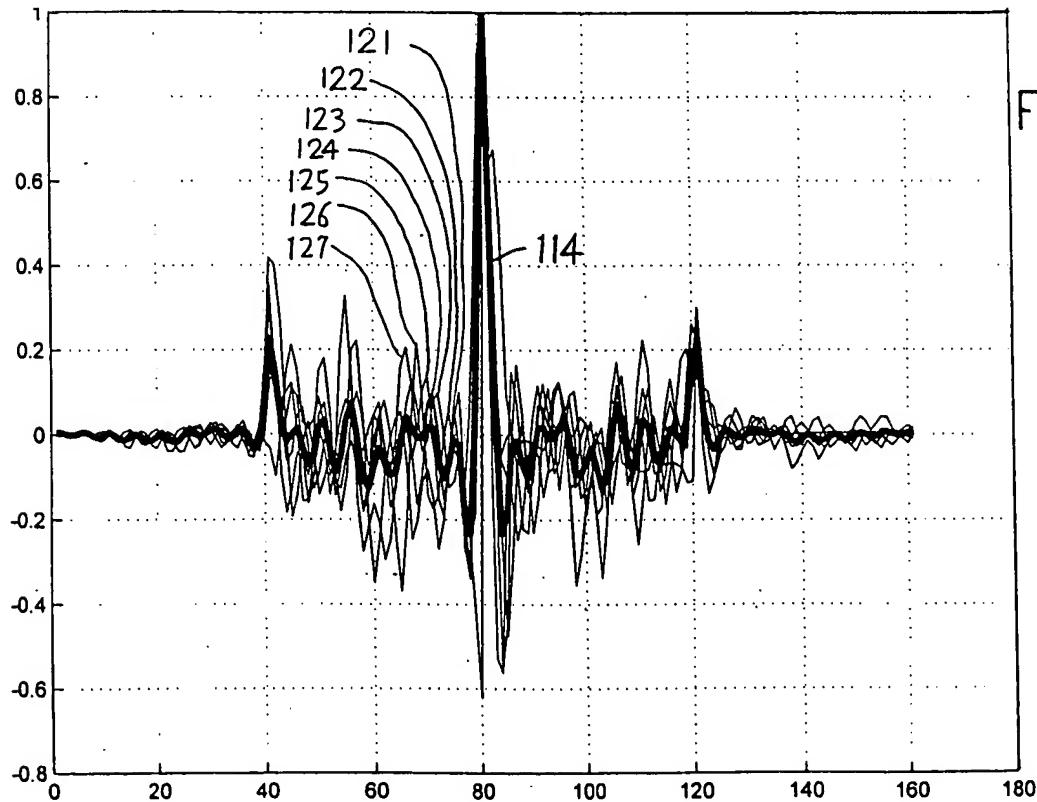

FIG.10

BEST AVAILABLE COPY

7/8

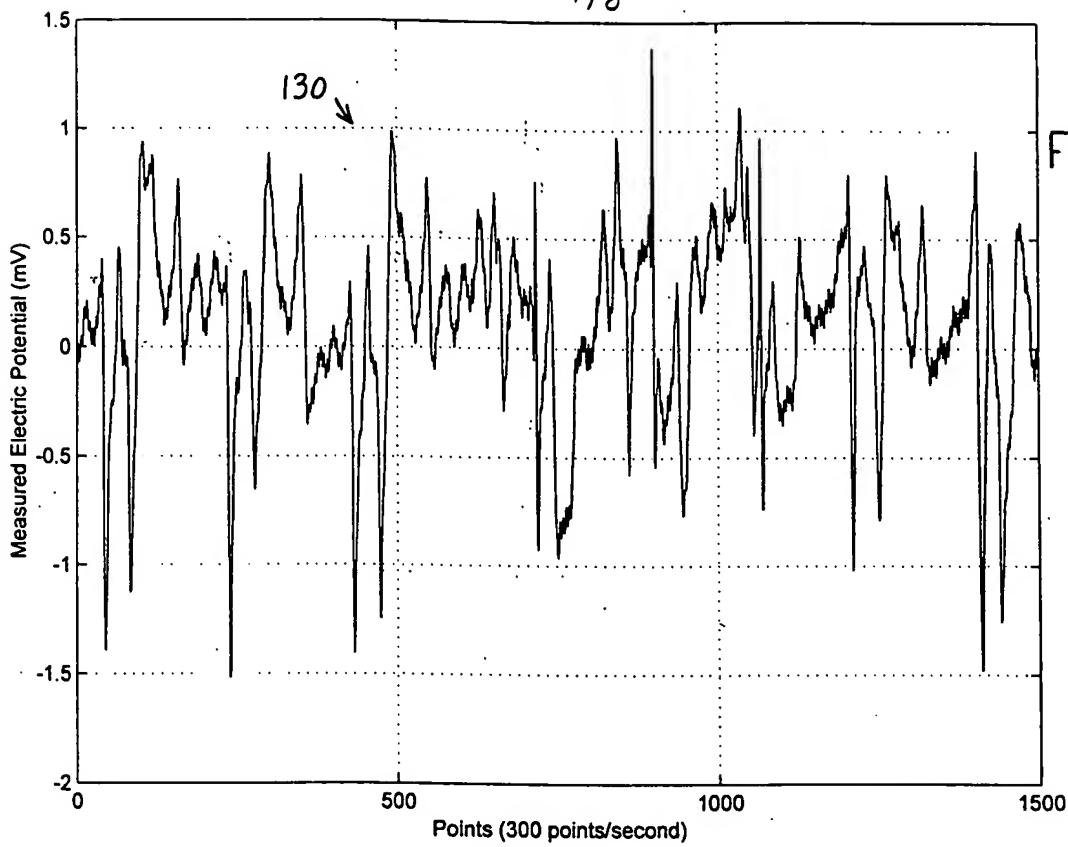

FIG.11

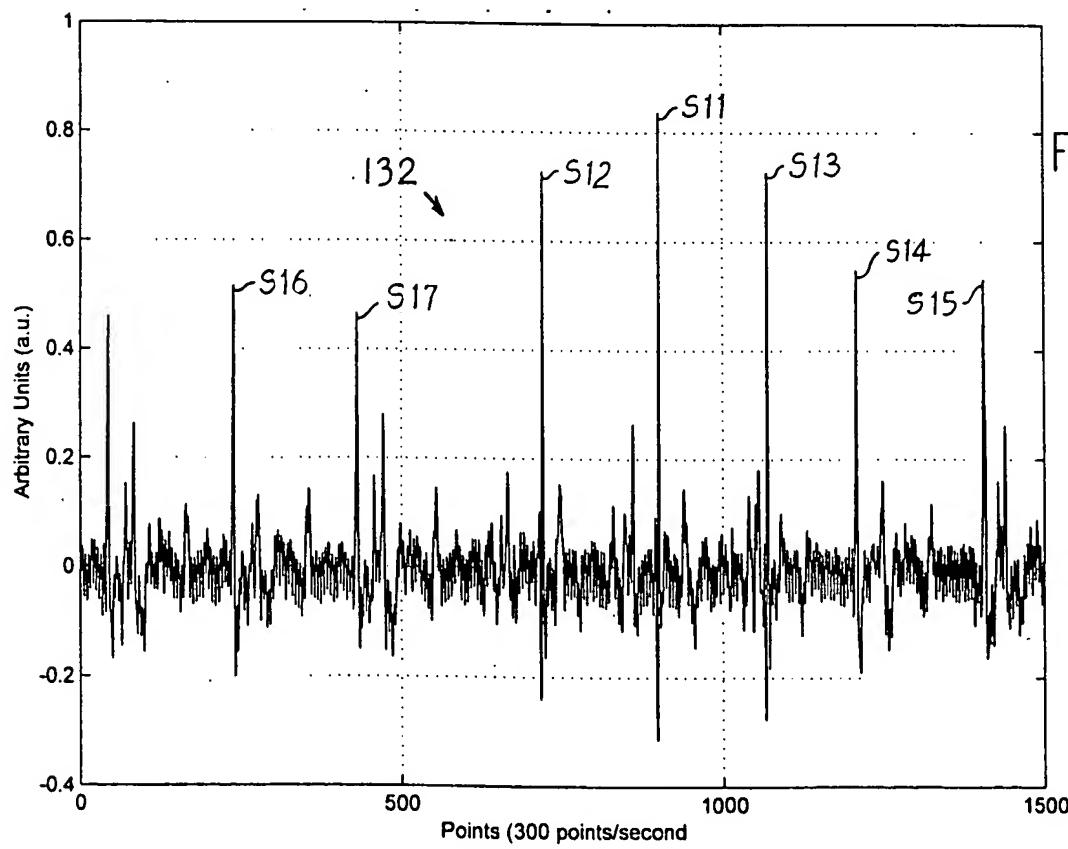

FIG.12

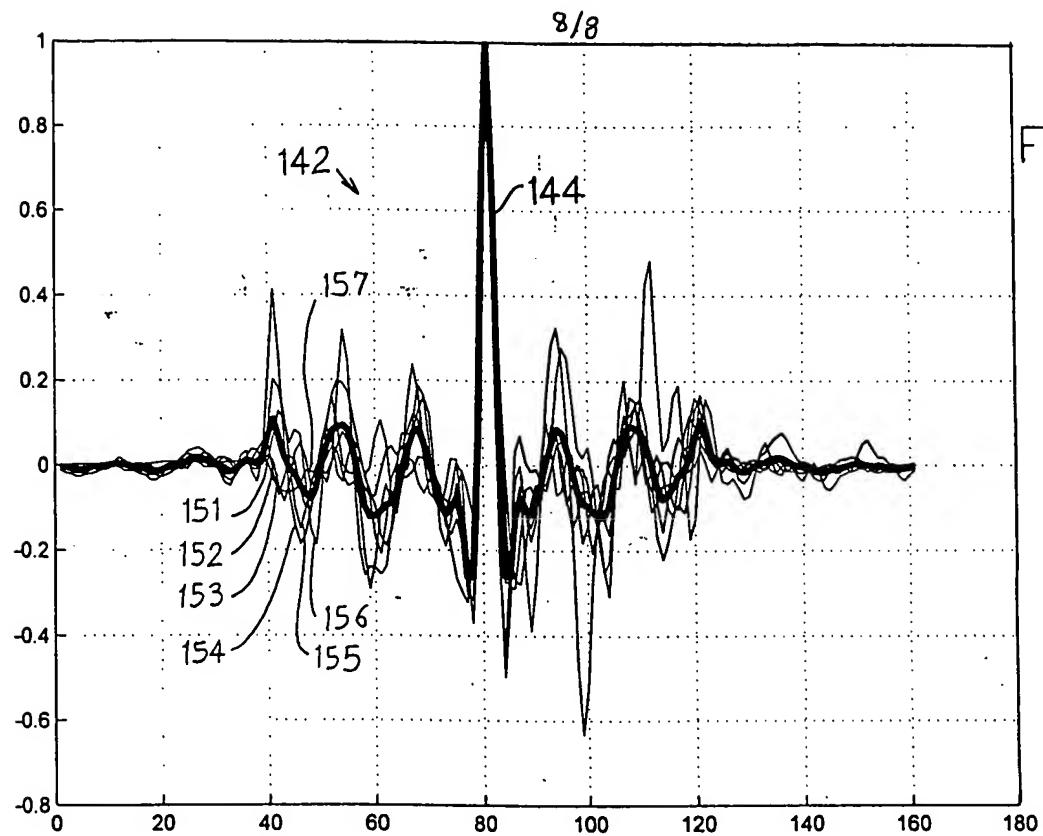

FIG.13

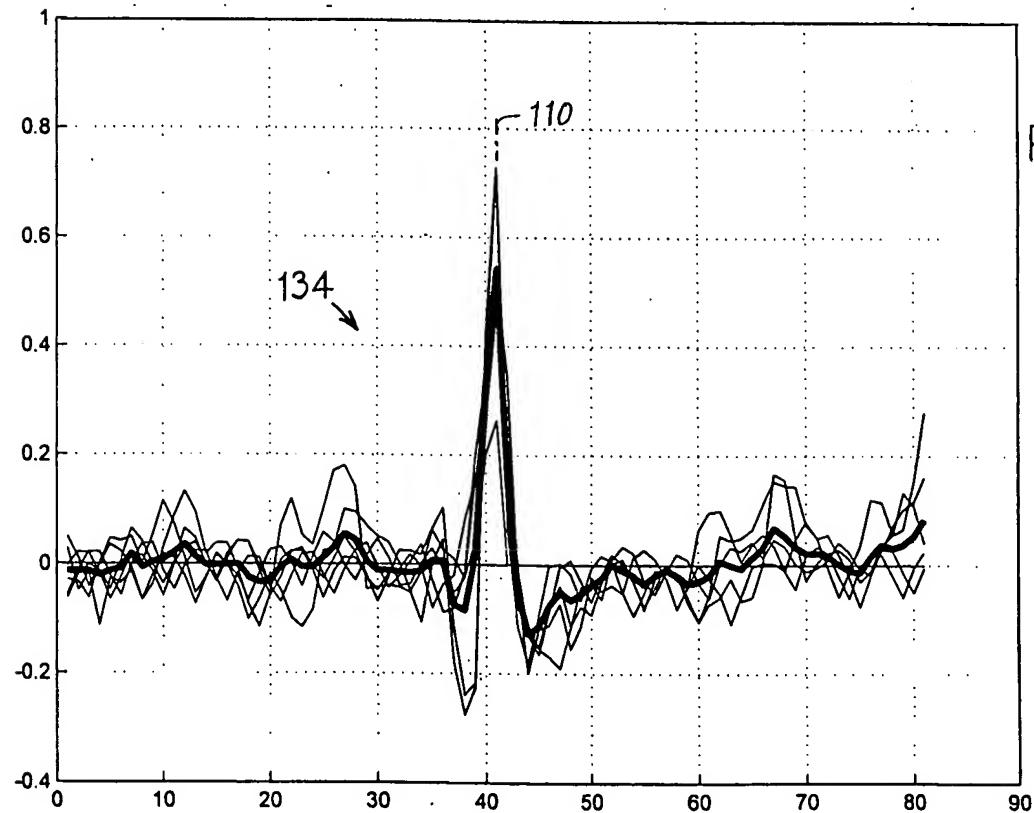

FIG.14

BEST AVAILABLE COPY